



PATIENT PRESENTING CLINICAL SIGNS

Audrey Fox History: Anorexia past 2 weeks, lethargy and “just off”. On Atopica and pentoxifylline for ear margin vasculitis.

SPECIES

Canine

Physical Examination: N/A.

Urinalysis: N/A.

BREED

Mexican Hairless

CBC: Normal.

Serum Biochemistry: Normal, including cPL.

Radiographic Findings: N/A.

SEX

FS

ULTRASONOGRAPHIC EXAMINATION OF THE ABDOMEN

AGE

Urinary System

14 years

Full urinary bladder with a normal thickness and appearance of the wall. Small amount of floating hyperechogenic sediment. No uroliths evident.

WEIGHT

29 #

Normal trigone area, proximal urethra, and iliac blood vessels.

Normal iliac lymph nodes. Ureters not visualized.

INTERPRETED BY

Normal renal size, with increased echogenic appearance, some loss of cortico-medullary differentiation, and normal blood flow, capsule, and pelvis.

Reproductive System

N/A.

Adrenal Glands

Normal shape, position, echogenic appearance, and size.

Spleen

Normal size and echogenic appearance. Smooth homogenous parenchyma, smooth curvi-linear capsule, and normal vasculature. Focal, irregular, hyperechogenic, non-vascularized parenchymal nodule in the body of the spleen. Do

Liver

Normal size, echogenic appearance, and portal markings. No nodules or masses evident. Full gall bladder containing normal anechoic bile. Normal thickness and appearance of the gall bladder wall. Normal bile duct.

Gastrointestinal

Normal appearance of the stomach, duodenum, small intestine, ileo-cecal junction, and colon with no loss of layering, normal wall thickness and peristaltic activity, and no distension of the lumen.

INVOICE

303075

DATE

6/28/22

Remo Lobetti, BVSc,
MMedVet (Med), PhD, Dipl.
ECVIM

IMAGING PERFORMED BY

Dr Nicole Gotfredson

HOSPITAL NAME

Buffalo Veterinary Clinic

REFERRING VET

Dr Garry Gotfredson



PATIENT *Pancreas*

Audrey Fox Normal size and echogenic appearance. Normal echogenic appearance of the mesentery and fat surrounding the pancreas.

SPECIES *Free Abdomen*

Canine No mesenteric lymphadenomegaly.
No ascites.

BREED

Mexican Hairless

ULTRASONOGRAPHIC FINDINGS

Primary findings:

- Splenic nodule.

SEX

FS

Secondary findings:

AGE

14 years

- Age-related renal changes.
- Urinary bladder sediment.

WEIGHT

29 #

INTERPRETATION OF THE FINDINGS & FURTHER RECOMMENDATIONS

Although the splenic nodule is most likely an incidental finding, focal splenitis, infarction, organized hematoma or abscess, granuloma, and neoplasia needs to be considered.

INTERPRETED BY

Remo Lobetti, BVSc,
MMedVet (Med), PhD, Dipl.
ECVIM

Further assessment would be urinalysis and possibly FNA cytology of the splenic nodule.

Specific treatment would be dependent on etiological diagnosis.

IMAGING PERFORMED BY

Dr Nicole Gotfredson

HOSPITAL NAME

Buffalo Veterinary Clinic

REFERRING VET

Dr Garry Gotfredson

INVOICE

303075

DATE

6/28/22



PATIENT IMAGES

Audrey Fox **Spleen**

SPECIES

Canine

BREED

Mexican Hairless

SEX

FS

AGE

14 years

WEIGHT

29 #



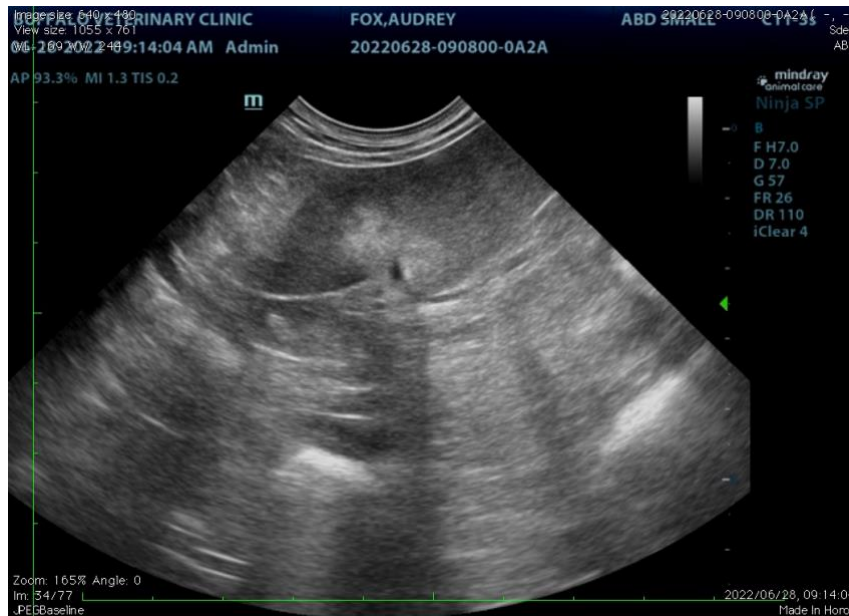

INTERPRETED BY

Remo Lobetti, BVSc,
MMedVet (Med), PhD, Dipl.
ECVIM

The information and recommendations provided are based on the images presented by the referring veterinarian. No evaluation can be communicated regarding pathology that was not visible in the image/video clips provided.

IMAGING PERFORMED BY

Dr Nicole Gotfredson

Thank you for this referral. If the clinical or image interpretation does not parallel your findings or if I can be of any further assistance, please contact me.

HOSPITAL NAME

Buffalo Veterinary Clinic

Remo Lobetti, BVSc, MMedVet (Med), PhD, Dipl. ECVIM (Internal Medicine)
rlobetti@mweb.co.za

REFERRING VET

Dr Garry Gotfredson

INVOICE

303075

DATE

6/28/22